RESEARCH



The spleen is the graveyard of CD4+ cells in patients with immunological failure of visceral leishmaniasis and AIDS



Luis Gustavo Cavalcante Reinaldo^{1,2}, Raimundo José Cunha Araújo Júnior^{2,3}, Thiago Melo Diniz¹, Rafael de Deus Moura^{1,3}, Antônio José Meneses Filho⁴, Caio Victor Verçosa de Macedo Furtado⁴, Washington Luis Conrado dos Santos⁵, Dorcas Lamounier Costa^{6,9}, Kelsen Dantas Eulálio⁷, Gabriel R. Ferreira⁸ and Carlos Henrique Nery Costa^{4,7,9*}

Abstract

Background Visceral leishmaniasis (VL), or kala-azar, is a common comorbidity in patients with AIDS in endemic areas. Many patients continue to experiences relapses of VL despite virological control, but with immunological failure. These patients remain chronically symptomatic with hypersplenism, for example with anemia, leukopenia, and thrombocytopenia, and are at risk of severe co-infection due to low CD4+ count. Therefore, in this study, splenectomized patients with VL and HIV infection were investigated to understand why the CD4+ count fails to recover in these patients, evaluating the importance of spleen mass for hypersplenism and immunological failure.

Methods From a retrospective open cohort of 13 patients who had previously undergone splenectomy as salvage therapy for relapsing VL, 11 patients with HIV infection were investigated. This study compared the patients' complete blood cell count (CBC) and CD4+ and CD8+ cell counts before and after splenectomy with respect to spleen weight.

Results CBC was substantially improved after splenectomy, indicating hypersplenism. However, to the best of our knowledge, this is the first study to show that spleen mass is strongly and negatively correlated with CD4+ cell count ($\rho = -0.71$, P = 0.015).

Conclusions This finding was unexpected, as the spleen is the most extensive lymphoid tissue and T-lymphocyte source. After reviewing the literature and reasoning, we hypothesized that the immunological failure was secondary to CD4+ loss initially by apoptosis in the spleen induced by productive HIV infection and, subsequently, by pyroptosis sustained by parasitic infection in spleen macrophages.

Keywords Visceral leishmaniasis, Kala-azar, *Leishmania infantum*, Hypersplenism, AIDS, T-lymphocytes, CD4+, CD8+, Macrophages, Immunological failure

*Correspondence: Carlos Henrique Nery Costa chncosta@gmail.com Full list of author information is available at the end of the article



© The Author(s) 2024. **Open Access** This article is licensed under a Creative Commons Attribution 4.0 International License, which permits use, sharing, adaptation, distribution and reproduction in any medium or format, as long as you give appropriate credit to the original author(s) and the source, provide a link to the Creative Commons licence, and indicate if changes were made. The images or other third party material in this article are included in the article's Creative Commons licence, unless indicated otherwise in a credit line to the material. If material is not included in the article's Creative Commons licence and your intended use is not permitted by statutory regulation or exceeds the permitted use, you will need to obtain permission directly from the copyright holder. To view a copy of this licence, visit http://creativecommons.org/licenses/by/A.0/. The Creative Commons Public Domain Dedication waiver (http://creativecommons.org/publicdomain/zero/1.0/) applies to the data made available in this article, unless otherwise stated in a credit line to the data.

Background

Visceral leishmaniasis (VL), or kala-azar, is responsible for significant morbidity in tropical and subtropical areas. The viscerotropic protozoa *Leishmania infantum* and *Leishmania donovani* are intracellular parasites of the mononuclear lineage called amastigotes. They are transmitted by sand flies and distributed mainly in the vertebrate host's spleen, liver, and bone marrow [1].

VL is also a common comorbidity in patients with HIV in endemic regions. Patients with low CD4+ cell counts in the first episode of VL develop frequent relapses that, despite the use of appropriate medications [2], persist chronically, with VL symptoms such as anemia, cachexia, hepatosplenomegaly, and decreased blood cell counts [3]. Importantly, even patients with virological control of HIV experience immunological failure, with very low CD4+ cell counts, and are at increased risk of opportunistic infections, successive hospitalizations, and death.

Splenectomy rescue therapy was previously performed in 13 patients with VL, with and without HIV infection, who were not responsive to secondary prophylaxis to VL as a salvage therapy, as splenectomy may be curative for patients with relapsing VL without immunosuppression [4]. This communication adds information but is now restricted to the 11 patients with HIV infection who underwent the surgical procedure. The study aims to describe the relationships between pre- and post-splenectomy complete blood count (CBC), and in particular CD4+ and CD8+ cell counts, with respect to the spleen mass as a way to understand the role of an enlarged spleen in relapses and immunological failure in co-infected patients.

Methods

Spleen donors were part of an open cohort study involving individuals with VL unresponsive to drug treatment, co-infected or not with HIV, followed in the Institute of Tropical Diseases "Natan Portella" in Teresina, Piauí, Brazil, from 2008 to 2019. The eligibility criteria for surgery were described elsewhere [4]. The last routine laboratory tests before splenectomy were registered as followed: CBC, blood CD4+ and CD8+ cell counts, HIV viral load, and C-reactive protein (CRP). Hemoglobin was used as a proxy for red cell count. Cell counts after surgery were also registered. The splenectomies were performed at the University Hospital of the Federal University of Piauí (HU-UFPI) and Hospital Getúlio Vargas (HGV) in Teresina, Brazil. Spleens were measured and weighed immediately after the surgery.

Pearson's and Spearman's correlation tests for spleen weight with pre- and post-splenectomy CD4+ and CD8+ cell counts, CBC, and CRP were analyzed when indicated using Stata 15.1 software (StataCorp LLC, College Station, TX, USA). Because of the small sample size, statistical significance in this study was achieved when there was a strong correlation coefficient, e.g., a value of approximately $\rho > 0.6$. Therefore, following standardized verbal and informal definitions, coefficients were assumed to have a robust correlation if they were >0.6, moderate if >0.4 to 0.6, weak if >0.2 to 0.4, and no association if they were 0.2 or less [5].

Results

Table 1 shows the primary patient data. There were 10 men and one woman; ages varied from 33 to 58 years, with a mean of 41.9 years. Spleen measurements were as follows: length of 12–27 cm, width of 8–17 cm, and thickness of 4–9 cm. Spleen weight varied from 295 to 1882 g, with a mean of 784 g (95% confidence interval (CI): 295–1882) and a median of 650 g (interquartile range:

Table 1 Characteristics and blood tests of	f 11 patients with re	lapsing visceral leishmaniasis	and AIDS who underwent splenectomy

Characteristic	Mean	95% CI	Median	Interquartile range
Age (years)	41.9	36.0-47.8	36.0	35.0-51.0
Male (%)	90.9	0.59–100.0	_	_
Female (%)	9.1	0.00-0.41	_	_
Spleen weight (g)	783.9	496.8-1071.0	650.0	550-1042
CD4+T-cells (cells/µl)	72.0	55.8-88.2	73	50–93
CD8+T-cells (cells/µl)	374.9	275.3-474.5	344	295-557
Hemoglobin (g/dl)	8.0	7.1–8.9	8.3	6.6-9.0
Leucocytes (cells/µl)	2190	1644.6-2735.4	2200	1430-2730
Platelets (platelets/µl)	126,472.7	98,965.8–153,979.7	120,000	93,000-150,000
C-reactive protein (mg/l)	4.1	1.3–6.8	3.2	2.4–3.4

550-1042). Patients were anemic and had leukopenia and thrombocytopenia, with mean hemoglobin of 8.0 g/dl, mean leucocytes of 2190 cells/ml, and mean platelets of 126,474/ml. CRP was low in seven patients and slightly elevated in two, with a mean of 4.1 mg/l. CD4+ T-cell count was measured from 9 to 323 days before splenectomy and ranged from 33 to 104 cells/ μ l, with a mean of 72 cells/µl and median of 73 cells/µl. CD8+ T-cells varied from 177 to 638 cells/ μ l, with a mean of 375 cells / µl and a median of 344 cells/ml. Viral load was undetectable in all patients. Additional file 1: Table S1 shows the dates and time elapsed between the last CD4+ count pre-splenectomy and the first count post-splenectomy. Additionally, the number of years between the diagnosis of HIV/AIDS and of VL up to splenectomy is shown in Additional file 2: Table S2, providing insight into the number of relapses experienced by each patient before splenectomy was performed.

Because the spleen weight was not normally distributed, the Spearman correlation test was performed to compare CBC, CD4+, and CD8+ with spleen weight. Table 2 shows the correlation analysis of spleen weight, and Fig. 1 illustrates the correlation of spleen mass with blood CD4+ cells. There was a weak negative correlation of CBC with hemoglobin ($\rho = -0.38$), a moderate negative correlation with leucocytes ($\rho = -0.52$, P = 0.103), and no

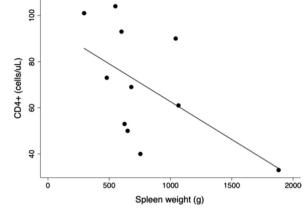

Fig. 1 Correlation of spleen weight and CD4+ cell count of 11 splenectomized patients with immunological failure due to visceral leishmaniasis and AIDS ($\rho = -0.71$, P = 0.015)

correlation with platelet count ($\rho = -0.16$). There was no correlation between spleen weight and CRP levels. There was a strong negative, statistically significant correlation between the pre-splenectomy CD4+ count and spleen weight ($\rho = -0.71$, P = 0.015) but no correlation of spleen mass with blood CD8+ ($\rho = 0.07$).

Table 3 shows the Pearson's correlation coefficient of CD4+ and CD8+ lymphocytes, hemoglobin, leucocytes,

Table 2 Spearman's correlation coefficients between spleen weight and CD4+ and CD8+ counts, hemoglobin, leukocytes, platelets, before and after splenectomy, and C-reactive protein levels in patients who underwent splenectomy with relapsing visceral leishmaniasis and AIDS

	Before splenectomy			After splenectomy		
Blood tests	Correlation	Category		Correlation	Category	
	coefficient	of	<i>p</i> -value	coefficient	of	p-
	(# patients)	correlation		(# patients)	correlation	value
CD4+	-0.71 (10)	Strong	0.015	-0.41 (11)	Moderate	0.244
CD8+	-0.07 (09)	Absent	0.830	0.29 (11)	Weak	0.444
Hemoglobin	-0.38 (11)	Weak	0.246	-0.39 (11)	Weak	0.235
Leucocytes	-0.52 (11)	Moderate	0.103	-0.05 (11)	Absent	0.873
Platelets	-0.16 (11)	Absent	0.631	0.08 (11)	Absent	0.811
C-reactive	0.08 (09)	Absent	0.847	-	-	-
protein						

counts of 11 patients with relapsing visceral leishmaniasis and AIDS who underwent splenectomy						
			Times	Correlation		
Blood counts	Before	After	increase of	coefficient		Category
	splenectomy	splenectomy	the mean	(no.	<i>p</i> -value	of
			(after/before)	patients)		correlation
CD4+	72.0	278.1	3.9	0.43 (10)	0.212	Moderate
CD8+	374.9	1,076.0	2.9	0.29 (09)	0.444	Weak
Hemoglobin*	8.0	10.2	1.3	0.30 (11)	0.376	Weak
Leucocytes	2,190.0	11,770.3	5.4	0.72 (11)	0.013	Strong
Platelets	126,472.7	292,663.6	2.3	0.44 (11)	0.172	Moderate

Table 3 Pearson's correlation coefficients before and after splenectomy of hemoglobin, leukocytes, platelets, and CD4+ and CD8+ counts of 11 patients with relapsing visceral leishmaniasis and AIDS who underwent splenectomy

*One patient received red cell transfusion immediately after splenectomy

and platelets. All counts increased after splenectomy at variable grades. Although hemoglobin increased 1.3 times, patients were still anemic, and the correlation between pre- and post-surgical measurements was weak (ρ =0.30). Leucocytes increased 5.4 times from leukopenia to leukocytosis levels, and pre- and post-surgical values were strongly correlated (ρ =0.72, *P*-value=0.013). Platelets increased 2.3 times, and the two values had a moderate correlation (ρ =0.44). After splenectomy, CD4+ increased 3.9-fold, reaching a mean of 278.1 cells/ µl, with values ranging from 135 to 614 cells/µl. The correlation coefficient with the antecedent measurement was 0.43. CD8+ cells increased 2.9-fold and were weakly correlated with pre-splenectomy values.

Discussion

This study describes the unexpected strong, negative association of spleen weight with CD4+ cell count in splenectomized patients with VL and AIDS and less expressive changes with CBC. To the best of our knowledge, this association between spleen mass and CD4+ count is the first to be described in VL and HIV infection, in either humans or experimental animals, although a previous study in Uganda had observed a slightly lower CD4+ cell count in healthy, HIV-negative individuals with larger spleens, as determined by palpation [6]. The present observation was made in the context of patients with VL and AIDS with very large spleens, with virological control but with immunological failure, and who underwent splenectomy, as previously reported. One patient had longer elapsed time between the low last CD4+ count and splenectomy. However, as he was in a new relapse, it can be inferred that the low count was stable over time, and therefore it is unlikely that the conclusion would have differed if the CD4+ count had been performed closer to the surgery date.

The human spleen architecture and function are divided into red and white pulps, and between them, the perifollicular zone. The observed low CBC counts were secondary to hypersplenism. In this condition, the red pulp of enlarged spleens sequesters, forming elements of the blood [7]. The correlation of reduced CBC with spleen mass was negative but only weak or moderate, possibly because of other pathogenetic mechanisms of VL [8]. Anemia had a more modest and slower recovery as it had a much longer recovery time than neutrophils and platelets. In contrast, the last two cellular elements had a fast recovery. They increased above normal levels, as noted previously [9, 10].

The most critical question of this study is why *L. infantum* was not controlled in our patients with AIDS, despite the anti-*Leishmania* treatment and combined antiretroviral therapy (cART). However, some immunocompetent patients fail when parasite resistance is not detected [11, 12]. Two patients of this cohort of initially 13 individuals who were not HIV-infected endured this enigmatic situation and were cured after splenectomy [4].

All patients had low CD4+ count, a pervasive observation in relapsing VL with AIDS [13]. CD4+ T-cells are the central mediators of immune response [14]. Low CD4+ is usually due to a lack of HIV treatment or treatment failure [15]. The mechanisms involved in the decreased CD4+ in HIV-infected patients without cART include the cytopathic effects of HIV in 5% of productively infected cells and 95% of non-productively infected bystander cells before cART is initiated. This process is

followed by a hyperactive state of the immune system characterized by high non-specific T-cell activation, proliferation, and turnover [16–19]. Even in patients with HIV without co-infections, CD4+ remains low despite being under virological control, for example, immunological failure or immunological non-response [20]. More recent studies propose that reduced thymic function and increased immune activation, followed by T-cell exhaustion and senescence, are the primary drivers of poor CD4+ T-lymphocyte reconstitution and immunological failure [21, 22]. However, several factors have been proposed to lead to immunological non-response, including nadir CD4+ count and the age at initiation of cART, among others [23, 24].

Relapses of VL are much more frequent in HIVinfected patients, which was evidenced by the fact that 11 of 13 co-infected patients experienced relapsing VL in this cohort, although less than 10% of VL patients have HIV infection in Brazil [3]. There are several reasons for VL relapses in patients with HIV. The most important seems to be the low CD4+ at VL diagnosis, as it predicts VL relapses [25], suggesting that an early poor protective host response before treatment allows parasite proliferation, which becomes uncontainable. However, our patients were experiencing low CD4+ counts and relapses while productive HIV infection was under control. The reason for this phenomenon, therefore, is critical component, as amastigote survival and relapses are made easier by the low CD4+ levels, which are unable to drive effective Th1 immune response against the parasite. Observations indicate that this immunological failure in patients with VL is driven by chronic immune activation followed by low thymic output and CD4+ and CD8+ exhaustion [26, 27].

The spleen is a productive source of CD4+ cells [28, 29]. The white pulp is composed of diverse cellular populations organized in the periarteriolar lymphoid sheaths (PALS), lymphoid follicles, and marginal zone, including CD4+, CD8+, and natural killer (NK) lymphocytes, monocytes, macrophages, dendritic cells, and plasma cells. The white pulp accounts for one fourth of the spleen mass and one fourth of the body's lymphoid system [7, 30–34]. Therefore, hypothetically, the larger the spleen, the greater the number of circulating CD4+ cells, contrary to what was observed.

The spleen is highly parasitized during VL without HIV infection [35-37], including during relapses [36, 38], and splenectomy is curative in patients without immunosuppression and improves those with HIV co-infection [4, 39, 40]. The importance of the spleen for the observed CD4+ drop is highlighted by the prolonged effect of splenectomy, as the CD4+ count remained correlated with previous spleen size after

splenectomy. Moreover, severe lymphopenia is a sign of severe VL and is observed in patients with VL independently of HIV infection [8]. Therefore, the spleen is critical for CD4+ drop during VL and seems crucial for relapses. The spleen is also critical in HIV infection. Patients with AIDS who underwent splenectomy had an increase in CD4+ number, and paradoxically, the CD4+ population was higher in the spleen of patients with HIV [41-43]. Finally, it has been shown that the spleen is the sanctuary for HIV during cART by clonal expansion and maintaining a large pool of proviruses [33]. Therefore, viscerotropic Leishmania and HIV meet in the spleen, and their coexistence explains why the spleen mass is so strongly correlated with peripheral CD4+ count. The large spleens of VL and AIDS patients highlight the importance of this co-localization with respect to the sharp decrease in CD4+. Because the average weight of the spleen in the patients with VL and AIDS observed in this study was over five times that in the non-diseased population (784 g versus 139 g) [44], the mean contribution of the spleen lymphoid tissue to the total number of lymphocytes has to be much higher than the one-fourth contribution in non-diseased patients [30], reaching 65% in average spleens and up to more than 80% in the heaviest spleen of this series. Therefore, the spleen lymphoid tissue acquired a critical role in lymphocyte count. Hence, it may be concluded that what happened in the spleen critically influenced the immune system of the patients with VL and AIDS.

Increased lymphocyte count is observed in infections involving splenomegaly and the lymphoid system, including acute HIV infection [45, 46]. However, instead of increasing T-lymphocyte proliferation, VL and AIDS comorbidity cleared the spleen of CD4+ cells that otherwise would be released for circulation. The conclusion from the data is obvious: the spleen is the "graveyard" of CD4+ cells in patients with relapsing VL and AIDS. Indeed, depopulation from PALS, where spleen T-lymphocytes are concentrated, is observed in patients with AIDS without VL [47]. The effect of splenectomy on increasing CD4+ is thus to free CD4+ cells from mass destruction in the spleen.

The most likely explanation for the immunological failure of patients with VL and AIDS seems to be the remarkable pro-inflammatory status of VL, with a high concentration of the circulating cytokines linked to the disease's pathogenicity [8, 48]. This process is sustained by pervasive macrophage and dendritic cell parasitic infection throughout all spleen regions, from the red pulp, marginal zone, and lymphoid follicles to the PALS, where T-lymphocytes are concentrated [37]. The macrophage-led spleen inflammatory status, as seen in

one non-HIV-infected patient [38], may release signs of transactivation of provirus-infected CD4+ driven by the innate immune response to viscerotropic *Leishmania*, allowing viral replication and inducing infected and bystander T-cell apoptosis and pyroptosis [17, 49]. Possible complementary mechanisms are the white pulp disorganization promoted by advanced VL [35, 37, 50] and transmission of provirus and incomplete HIV DNA from infected CD4+ and macrophages to resting CD4+ cells [17, 19, 49, 51–54].

Contrary to CD4+, CD8+ cell count was not correlated with spleen mass in our patients. This finding is likely due to the independence of CD8+ from the spleen, as observed in mice compared to CD4+ [55]. On the other hand, before splenectomy, CD8+ counts were at their lower limits of normality, indicating that the large and inflamed spleen also led to some CD8+ loss, as observed in the peripheral blood, in line with the lower CD8+ counts in patients with VL before treatment [50]. Accordingly, CD8+ cells may become activated and exhausted due to the proximity of the inflamation to the amastigote-infected macrophages [26] with CD4+ in the PALS [34, 37]. Indeed, reduced CD8+ count has already been observed at the advanced stages of viscerotropic Leishmania and HIV co-infection [26, 56]. Hence, it seems reasonable that decreased CD8+ count may represent the last drop necessary for the final stage of the immunological failure to control parasite proliferation in relapsing VL.

Developing approaches to overcome the immunological failure that perpetuates VL relapses in HIV-infected patients is essential to restoring health and improving survival. An immunological approach could include drugs to increase CD4+ levels (interleukin [IL]-2, IL-7) or inhibit pro-apoptotic molecules, such as PD-1/PD-1L and CTLA-4/CD28. Residual HIV replication is seen as an additional mechanism driving immunological failure. Because most patients were treated before the introduction of the more potent antivirals CCR5 and integrase inhibitors, these drugs are proper candidates for testing the hypothesis to improve the prognosis of coinfected patients. Anti-inflammatory drugs such as steroids, mesalamine, and statins are also under evaluation. To enhance parasite clearance, combination therapy of antiparasitic treatments is now recommended for East Africa and India and may also be used in areas of L. infantum transmission, which holds promise for these patients [57, 58]. Finally, splenectomy has been tried and seems beneficial, but it is also risky [4]. Hence, there are some hopeful alternatives for a condition that dramatically worsens the quality of life of persons living with HIV in areas where VL is endemic.

Conclusions

Despite the small sample and the lack of sophisticated analysis and pathology data for this study, the observations described herein shed light on immunological failure and relapsing VL. Initially unnoticed HIV infection likely drives low CD4+ count, allowing the development of VL. After that, amastigote proliferation inside macrophages increases the spleen size and splenic inflammation. Meanwhile, the host's inflammatory immune response to the parasite depletes CD4+ cells, establishing a positive feedback loop that allows parasite replication despite HIV control. In later stages, CD8+ depletion could weaken the control of infected macrophages, driving the disease to severe immunological failure at its final stage. These hypotheses, however, need to be tested with appropriate molecular and histopathological studies. Our stored spleen and serum samples will help to clarify these crucial issues for patients with a poor prognosis and without a consolidated treatment strategy, providing hope for new treatments and approaches.

Supplementary Information

The online version contains supplementary material available at https://doi. org/10.1186/s13071-024-06151-6.

Additional file 1: Table S1. Dates of CD4+ count and of splenectomy. Additional file 2: Table S2. Elapsed time between the diagnosis of visceral leishmaniasis and HIV/AIDS and splenectomy.

Acknowledgements

We thank the Instituto de Doenças Tropicais Natan Portella and the Hospital Universitário da Universidade Federal do Piauí for supporting the study.

Author contributions

LGCR collected the data and performed the splenectomy. RJCAJ and TMD performed the surgery. RDM weighed the spleens. AJMF and CVVMF stored the data. WLCS revised the manuscript. DLC revised and edited the manuscript. KDS collected the data and followed the patients. GRF stored the data and revised the manuscript. CHNC followed the patients and conceived, wrote and edited the manuscript.

Funding

This work was supported in part by the Brazilian National Council for Scientific and Technological Development—CNPq [302571/2015-9 to CHNC, 126588/2014-7 to AJM, and 306779/2017 to WLCS].

Availability of data and materials

The full dataset was published as additional file material of reference #4, but as a small change was introduced, the most recent version can be requested from the corresponding author.

Declarations

Ethics approval and consent to participate

The study was submitted to the Ethics Committee of the HU-UFPI University Hospital and approved with number 2428145.

Consent for publication

Not applicable.

Competing interests

The authors declare that they have no competing interests.

Author details

¹ University Hospital of the Federal University of Piauí, Teresina, Brazil. ²Hospital Getúlio Vargas, Teresina, Brazil. ³Department of Community Medicine, Federal University of Piauí, Teresina, Brazil. ⁴Department of Community Medicine, Federal University of Piauí, Teresina, Brazil. ⁵Oswaldo Cruz Foundation, Gonçalo Moniz Institute, Salvador, Brazil. ⁶Maternal and Child Department, Federal University of Piauí, Teresina, Brazil. ⁷Instituto de Doenças Tropicais Natan Portella, Teresina, Brazil. ⁸Department of Microbiology-Infectious Disease and Immunology, Faculty of Medicine, University Laval, Laval, QC, Canada. ⁹Intelligence Center for Emerging and Neglected Tropical Diseases, Teresina, Brazil.

Received: 22 October 2023 Accepted: 22 January 2024 Published online: 15 March 2024

References

- 1. Burza S, Croft SL, Boelaert M. Leishmaniasis. Lancet. 2018;392:951–70.
- Diro E, Lynen L, Ritmeijer K, Boelaert M, Hailu A, van Griensven J. Visceral leishmaniasis and HIV coinfection in East Africa. PLoS Negl Trop Dis. 2014;8:2869.
- Lindoso J, Moreira C, Cunha M, Queiroz IT. Visceral leishmaniasis and HIV coinfection: current perspectives. HIV/AIDS - Res Palliat Care. 2018;10:193–201.
- Reinaldo LGC, Araújo-Júnior RJC, Diniz TM, Moura RD, Meneses-Filho AJ, Furtado CVVM, et al. splenectomy in patients with Visceral Leishmaniasis resistant to conventional therapy and secondary prophylaxis: a retrospective cohort. Am J Trop Med Hyg. 2022;107:342–8.
- LaMorte WW. Evaluating association between two continuous variables. Boston: Boston University School of Public Health; 2021.
- Ruzagira E, Abaasa A, Levin J, Bahemuka U, Bwanika A, Amornkul PN, et al. Haematological and biochemistry laboratory abnormalities associated with splenomegaly in asymptomatic adults in Masaka, Uganda: implications for HIV biomedical prevention trials. Trop Med Int Heal. 2009. https://doi.org/10.1111/j.1365-3156.2009.02428.x.
- Kashimura M. The human spleen as the center of the blood defense system. Int J Hematol. 2020;112:147–58. https://doi.org/10.1007/ s12185-020-02912-y.
- Costa CHN, Chang KP, Costa DL, Cunha FVM. From infection to death: an overview of the pathogenesis of *Visceral Leishmaniasis*. Pathogens. 2023;12:969.
- Toutouzas KG, Velmahos GC, Kaminski A, Chan L, Demetriades D. leukocytosis after posttraumatic splenectomy. Arch Surg. 2002;137:924-8. https:// doi.org/10.1001/archsurg.137.8.924.
- Lima SS, Braz DC, Silva VC, Farias TJC, Zacarias DA, Carlos J, et al. Biomarkers ers of the early response to treatment of visceral leishmaniasis: a prospective cohort study. Parasite Immunol. 2021. https://doi.org/10.1111/pim. 12797.
- Kip AE, Blesson S, Alves F, Wasunna M, Kimutai R, Menza P, et al. Low antileishmanial drug exposure in HIV-positive visceral leishmaniasis patients on antiretrovirals: an Ethiopian cohort study. J Antimicrob Chemother. 2021;76:1258–68.
- Ponte-Sucre A, Gamarro F, Dujardin JC, Barrett MP, López-Vélez R, García-Hernández R, et al. Drug resistance and treatment failure in leishmaniasis: A 21st century challenge. PLoS Negl Trop Dis. 2018. https://doi.org/10. 1371/journal.pntd.0006052.
- Akuffo H, Costa C, van Griensven J, Burza S, Moreno J, Herrero M. New insights into leishmaniasis in the immunosuppressed. PLoS Negl Trop Dis. 2018. https://doi.org/10.1371/journal.pntd.0006375.
- Chopp L, Redmond C, O'Shea JJ, Schwartz DM. From thymus to tissues and tumors: a review of T-cell biology. J Allergy Clin Immunol. 2023;151:81–97.
- 15. Aldous JL, Haubrich RH. Defining treatment failure in resource-rich settings. Curr Opin HIV AIDS. 2009;4:459–66.
- Okoye AA, Picker LJ. <scp>CD</scp> 4 ⁺ T-cell depletion in <scp>HIV</scp> infection: mechanisms of immunological failure. Immunol Rev. 2013;254:54–64. https://doi.org/10.1111/imr.12066.

- Doitsh G, Greene WC. Dissecting how CD4T cells are lost during HIV infection. Cell Host Microbe. 2016;19:280–91.
- Vidya Vijayan KK, Karthigeyan KP, Tripathi SP, Hanna LE. Pathophysiology of CD4+ T-Cell depletion in HIV-1 and HIV-2 Infections. Front Immunol. 2017;23:8. https://doi.org/10.3389/fimmu.2017.00580/full.
- Bell LCK, Noursadeghi M. Pathogenesis of HIV-1 and *Mycobacterium tuberculosis* co-infection. Nat Rev Microbiol. 2018;16:80–90.
- Paim AC, Badley AD, Cummins NW. Mechanisms of human immunodeficiency virus-associated lymphocyte regulated cell death. AIDS Res Hum Retroviruses. 2020;36:101–15. https://doi.org/10.1089/aid.2019.0213.
- Dos Santos Guedes MC, Carvalho-Silva WHV, Andrade-Santos JL, Brelaz-de-Castro MCA, Souto FO, Guimarães RL. Thymic exhaustion and increased immune activation are the main mechanisms involved in impaired immunological recovery of HIV-positive patients under ART. Viruses. 2023;15:440.
- Yan L, Xu K, Xiao Q, Tuo L, Luo T, Wang S, et al. Cellular and molecular insights into incomplete immune recovery in HIV/AIDS patients. Front Immunol. 2023. https://doi.org/10.3389/fimmu.2023.1152951/full.
- Cenderello G, De Maria A. Discordant responses to cART in HIV-1 patients in the era of high potency antiretroviral drugs: clinical evaluation, classification, management prospects. Expert Rev Anti Infect Ther. 2016;14:29– 40. https://doi.org/10.1586/14787210.2016.1106937.
- Bono V, Augello M, Tincati C, Marchetti G. Failure of CD4+ T-cell recovery upon virally-effective cART: an enduring gap in the understanding of HIV+ immunological non-responders. New Microbiol. 2022;45:155–72.
- Cota G, Erber AC, Schernhammer E, Simões TC. Inequalities of visceral leishmaniasis case-fatality in Brazil: a multilevel modeling considering space, time, individual and contextual factors. PLoS Negl Trop Dis. 2021;15:0009567.
- Silva-Freitas ML, Corrêa-Castro G, Cota GF, Giacoia-Gripp C, Rabello A, Teixeira Dutra J, et al. impaired thymic output can be related to the low immune reconstitution and T cell repertoire disturbances in relapsing *Visceral Leishmaniasis* associated HIV/AIDS patients. Front Immunol. 2020;20:11. https://doi.org/10.3389/fimmu.2020.00953/full.
- Silva-Freitas ML, Cota GF, Machado-de-Assis TS, Giacoia-Gripp C, Rabello A, Da-Cruz AM, et al. Immune activation and bacterial translocation: a link between impaired immune recovery and frequent *Visceral Leishmaniasis* relapses in HIV-infected patients. PLoS One. 2016. https://doi.org/10. 1371/journal.pone.0167512.
- Kumar BV, Connors TJ, Farber DL. Human T cell development, localization, and function throughout life. Immunity. 2018;48:202–13.
- Miron M, Meng W, Rosenfeld AM, Dvorkin S, Poon MML, Lam N, et al. Maintenance of the human memory T cell repertoire by subset and tissue site. Genome Med. 2021;13:100. https://doi.org/10.1186/ s13073-021-00918-7.
- Cesta MF. Normal structure, function, and histology of the Spleen. Toxicol Pathol. 2006;34:455–65. https://doi.org/10.1080/01926230600867743.
- 31. Mebius RE, Kraal G. Structure and function of the spleen. Nat Rev Immunol. 2005;5:606–16.
- 32. Bronte V, Pittet MJ. The Spleen in local and systemic regulation of immunity. Immunity. 2023;56:1152.
- Nolan DJ, Rose R, Rodriguez PH, Salemi M, Singer EJ, Lamers SL, et al. The Spleen is an HIV-1 sanctuary during combined antiretroviral therapy. AIDS Res Hum Retroviruses. 2018;34:123–5. https://doi.org/10.1089/aid. 2017.0254.
- Lewis SM, Williams A, Eisenbarth SC. Structure and function of the immune system in the spleen. Sci Immunol. 2019. https://doi.org/10. 1126/sciimmunol.aau6085.
- Veress B, Omer A, Satir AA, El Hassan AM. Morphology of the spleen and lymph nodes in fatal Visceral leishmaniasis. Immunology. 1977;33:605–10.
- Chulay JD, Bryceson ADM. Quantitation of amastigotes of *Leishmania* Donovani in smears of splenic aspirates from patients with Visceral Leishmaniasis. Am J Trop Med Hyg. 1983;32:475–9. https://doi.org/10.4269/ ajtmh.1983.32.475.
- Hermida MR, Melo CVB, Lima S, Oliveira GG. Histological disorganization of spleen compartments and severe visceral leishmaniasis. Front Cell Infect Microbiol. 2018;8:394.
- Washington Santos LC, Pagliari C, Santos LG, Almeida Valter A, Thiago LV, et al. A case of conventional treatment failure in visceral leishmaniasis: leukocyte distribution and cytokine expression in splenic compartments. BMC Infect Dis. 2014;4:491. https://doi.org/10.1186/1471-2334-14-491.

- Troya J, Casquero A, Muñiz G, Fernandez-Guerreo ML, Górgolas M. The role of splenectomy in HIV-infected patients with relapsing visceral leishmaniasis. Parasitology. 2006;134:621–4.
- Reinaldo LGC, Araújo-Júnior RJC, Diniz TM, Moura RD, Meneses-Filho AJ, Furtado CVVM, et al. splenectomy in patients with visceral leishmaniasis resistant to conventional therapy and secondary prophylaxis: a retrospective cohort. Am J Trop Med Hyg. 2022. https://doi.org/10.4269/ajtmh. 21-0376.
- Fairley CK, Spelman D, Street A, Jennens ID, Spicer WJ, Crowe S. CD4 lymphocyte numbers after splenectomy in patients infected with the human immunodeficiency virus. Int J STD AIDS. 1994;5:177–81. https://doi.org/ 10.1177/095646249400500304.
- Tunkel AR, Kelsall B, Rein MF, Innes DJ, Saulsbury FT, Vollmer K, et al. Increase in CD4 lymphocyte counts after splenectomy in HIV-infected patients. Am J Med Sci. 1993;306:105–10.
- Tsoukas CM. Effect of splenectomy on slowing human immunodeficiency virus disease progression. Arch Surg. 1998;133:25.
- 44. Molina DK, DiMaio VJM. Normal organ weights in men. Am J Forensic Med Pathol. 2012;33:368–72.
- 45. Lanzkowsky P. Lymphadenopathy and splenomegaly manual of pediatric hematology and oncology. Amsterdam: Elsevier; 2011.
- Robb ML, Eller LA, Kibuuka H, Rono K, Maganga L, Nitayaphan S, et al. Prospective study of acute HIV-1 infection in adults in East Africa and Thailand. N Engl J Med. 2016;374:2120–30. https://doi.org/10.1056/ NEJMoa1508952.
- Falk S, Stutte H. The spleen in HIV infection morphological evidence of HIV-associated macrophage dysfunction. Res Virol. 1990;141:161–9.
- Costa DL, Rocha RL, Carvalho RMA, Lima-Neto AS, Harhay MO, Costa CHN, et al. Serum cytokines associated with severity and complications of kalaazar. Pathog Glob Health. 2013;107:78–87.
- Calado M, Pires D, Conceição C, Ferreira R, Santos-Costa Q, Anes E, et al. Cell-to-cell transmission of HIV-1 and HIV-2 from infected macrophages and dendritic cells to CD4+ T lymphocytes. Viruses. 2023;15:1030.
- Rohtagi A, Agarwal SK, Bose M, Chattopadhya D, Saha K. Blood, bone marrow and splenic lymphocyte subset profiles in Indian visceral leishmaniasis. Trans R Soc Trop Med Hyg. 1996;90:431–4. https://doi.org/10. 1016/S0035-9203(96)90537-4.
- Williams SA, Greene WC. Regulation of HIV-1 latency by T-cell activation. Cytokine. 2007;39:63–74.
- Groot F, Welsch S, Sattentau QJ. Efficient HIV-1 transmission from macrophages to T cells across transient virological synapses. Blood. 2008;111:4660–3.
- Kruize Z, Kootstra NA. The role of macrophages in HIV-1 persistence and pathogenesis. Front Microbiol. 2019;5:10. https://doi.org/10.3389/fmicb. 2019.02828/full.
- Hendricks CM, Cordeiro T, Gomes AP, Stevenson M. The interplay of HIV-1 and macrophages in viral persistence. Front Microbiol. 2021;7:12. https:// doi.org/10.3389/fmicb.2021.646447/full.
- Dai Z, Lakkis FG. Cutting edge: secondary lymphoid organs are essential for maintaining the CD4, but not CD8, naive T cell pool. J Immunol. 2001;167:6711–5.
- Takele Y, Mulaw T, Adem E, Shaw CJ, Franssen SU, Womersley R, et al. Immunological factors, but not clinical features, predict visceral leishmaniasis relapse in patients co-infected with HIV. Cell Reports Med. 2022;3:100487.
- 57. Burza S, Mahajan R, Kazmi S, Alexander N, Kumar D, Kumar V, et al. Am bisome monotherapy and combination am bisome–miltefosine therapy for the treatment of *Visceral Leishmaniasis* in patients coinfected with human immunodeficiency virus in India: a randomized open-label, parallel-arm, phase 3 trial. Clin Infect Dis. 2022;75:1423–32.
- WHO. World Health Organization. WHO guidelines for the treatment of visceral leishmaniasis in HIV co-infected patients in East Africa and South-East Asia. 2022.

Publisher's Note

Springer Nature remains neutral with regard to jurisdictional claims in published maps and institutional affiliations.